

Journal homepage: www.iberoamjmed.com

Original article

Spleen: an organ of multiple shapes

Serghei Covantev a,* D, Rasul Uzdenov b, Daria Turovets c, Olga Belic a

- ^a Department of Human Anatomy, State University of Medicine and Pharmacy «Nicolae Testemiṭanu», Chisinau, Republic of Moldova
- ^b Department of Hospital Surgery with The Course of Anesthesiology and Intensive Care, North Caucasian State Academy, Russian Federation
- ^c Department of Surgery, Russian Medical Academy of Continuous Professional Education, Moscow, Russian Federation

ARTICLE INFO

Article history:
Received 07 August 2021
Received in revised form
23 September 2021
Accepted 04 October 2021

Keywords: Spleen Splenic shape Dissection Anatomy

ABSTRACT

<u>Introduction</u>: The spleen is located in the upper part of the abdominal cavity. As an organ, the spleen can have various shapes and size.

<u>Material and methods</u>: The human spleen was studied in 273 cadavers (154 men and 119 women) who did not have diseases of the spleen. The shape of the spleen was analyzed based on splenic index, Michels classification.

Results: The most common shape of the spleen in men is the elongated one. It was encountered in 79 (51.3%) cases out of 154. In women, the most common shape was the intermediate. It was encountered in 51 (42.9%) of the 119 cases. Based on Michels classification the clinoid (wedge) shape was encountered in 102 (37.74%) cases, triangular in 59 (21.83%) and tetrahedral in 30 (11.1%). In 30.26% the shape of the spleen couldn't be classified according to Michels classification. In 21 cases (7.77%) the spleen had a flat shape; in 27 (9.99%) – dome-shaped; in 1 case (0,37%) – Z-shape; in 18 (6.66%) – round shape; in 6 (2.22%) – irregular shape; in 2 (0.66%) - shape with a node in the hilum; in 1 (0,37%) – rhomboid shape, in 2 (0,74%) – bilobed shape and in 4 cases (1,48%) – lobular shape. The splenic fissures located on the upper edge of the organ were found in 81 (29.91%) cases, and also on the lower edge - in 41 (14.02%) cases. In 13 (4.67%) cases fissures were encountered on both sides. In 148 (51.4%) cases the spleen had no fissures on its surface.

<u>Conclusions</u>: The spleen has various shapes beyond the classical wedge, triangular and tetrahedral. All of these shapes do not represent a pathological finding but in certain situation may require further analysis and interpretation depending on the imaging technique and experience of the physician.

© 2021 The Authors. Published by Iberoamerican Journal of Medicine. This is an open access article under the CC BY license (http://creativecommons.org/licenses/by/4.0/).

^{*} Corresponding author.

Bazo: un órgano de múltiples formas

INFO. ARTÍCULO

Historia del artículo: Recibido 07 Agosto 2021 Recibido en forma revisada 23 Septiembre 2021 Aceptado 04 Octubre 2021

Palabras clave: Bazo Forma esplénica Disección Anatomía

RESUMEN

<u>Introducción</u>: el bazo se localiza en la parte superior de la cavidad abdominal. Como órgano, el bazo puede tener varias formas y tamaños.

<u>Material y métodos</u>: Se estudió el bazo humano en 273 cadáveres (154 hombres y 119 mujeres) que no tenían enfermedades del bazo. La forma del bazo se analizó con base en el índice esplénico, clasificación de Michels.

Resultados: La forma más común del bazo en los hombres es la alargada. Se encontró en 79 (51,3%) casos de 154. En las mujeres, la forma más común fue la intermedia. Se encontró en 51 (42,9%) de los 119 casos. Según la clasificación de Michels, la forma clinoide (cuña) se encontró en 102 (37,74%) casos, triangular en 59 (21,83%) y tetraédrica en 30 (11,1%). En un 30,26%, la forma del bazo no se pudo clasificar según la clasificación de Michels. En 21 casos (7,77%) el bazo tenía forma plana; en 27 (9,99%) - en forma de cúpula; en 1 caso (0,37%) - forma de Z; en 18 (6,66%) - forma redonda; en 6 (2,22%) - forma irregular; en 2 (0,66%) - forma con un nodo en el hilio; en 1 (0,37%) - forma romboide, en 2 (0,74%) - forma bilobulada y en 4 casos (1,48%) - forma lobular. Las fisuras esplénicas ubicadas en el borde superior del órgano se encontraron en 81 (29,91%) casos, y también en el borde inferior, en 41 (14,02%) casos. En 13 (4,67%) casos se encontraron fisuras en ambos lados. En 148 (51,4%) casos el bazo no presentaba fisuras en su superficie.

<u>Conclusiones</u>: El bazo tiene varias formas más allá de la clásica cuña, triangular y tetraédrica. Todas estas formas no representan un hallazgo patológico, pero en determinadas situaciones pueden requerir un mayor análisis e interpretación según la técnica de imagen y la experiencia del médico.

© 2021 Los Autores. Publicado por Iberoamerican Journal of Medicine. Éste es un artículo en acceso abierto bajo licencia CC BY (http://creativecommons.org/licenses/by/4.0/).

HOW TO CITE THIS ARTICLE: Covantev S, Uzdenov R, Turovets D, Belic O. Spleen: an organ of multiple shapes. Iberoam J Med. 2021;3(4):326-331. doi: 10.53986/ibjm.2021.0052.

1. INTRODUCTION

In the first half of the XX century, there was little interest in the spleen. However, in 1911 Micheli F. performed the first splenectomy for the treatment of hemolytic anemia, and in 1916, Kaznelson performed the same operation for the treatment of autoimmune thrombocytopenic purpura [1, 2]. These two operations give a new rise for the study of this organ, including its anatomy. Splenectomies are becoming widely practiced, but they have not always been performed according to strict guidelines. For decades 20-40% of splenectomies in large medical centers have been performed without proper clinical indications [3].

The spleen is located in the upper part of the abdominal cavity. As an organ, the spleen can have various shapes and size. The volume and mass of the spleen varies depending

on the sex, the type of body constitution, the hematopoietic activity and the amount of blood stored in the spleen. The shape and size of the spleen change during ontogenesis. This is partially due to the pressure exerted by the adjacent organs on the spleen [4, 5].

Abdominal surgery is founded on a profound understanding of the anatomy including developmental variations [4]. To avoid some operative complications, we must take into account the diversity of shapes, surfaces, boundaries and dimensions of the spleen and its relationships with adjacent organs [5, 6]. Different splenic shapes and variations can lead to misdiagnosis particularly in patients with abdominal traumas.

2. MATERIAL AND METHODS

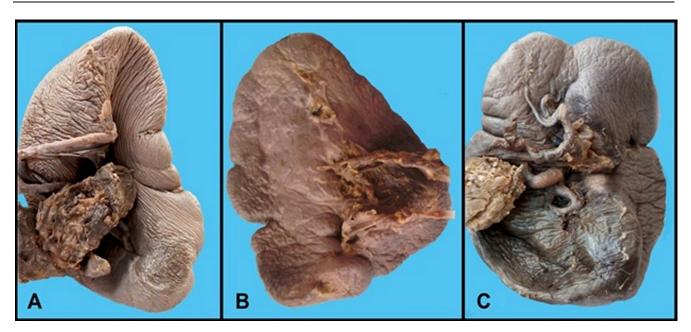

Figure 1: Splenic shape. A: wedge, B: triangular; C: tetrahedrical.

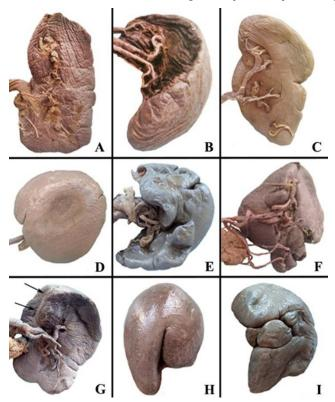

Figure 2: Rare splenic shapes. A: flat shape; B: domeshaped; C: Z-shaped; D: round shape; E: irregular shape; F: rhomboid G: shape with a node; H: bilobed shape; I: lobular shape.

The human spleen was studied according to sex belonging to a group of 273 cadavers (154 men and 119 women), who did not have diseases of the spleen. The organs were fixed in a 10% formalin solution for seven days and then carefully dissected. The study was conducted according to

the ethical laws of the institution and was approved by the ethical commission (19.08.2018 nr. 80). The shape of the spleen was analyzed based on splenic index (SI), which was defined as: width of the spleen divided by length of the spleen and multiplied by 100% (proposed by Inakov A.K., 1985). When the SI is less than 63% the spleen has elongated shape. If the SI is between 63% and 76% the shape is intermediate. When the SI is more than 76% the shape is round [11]. We also documented the shape of the spleen according to Michels classification (Figure 1) and other rare shapes (Figure 2) [5]. Statistical analysis was performed with the assistance of SPSS version 20 with the uses of modules of the program. The difference between means was assessed suing t-test. A p less than 0.05 was regarded as statistically significant.

3. RESULTS

Based on the available data (table 1), the most common shape of the spleen in men is the elongated one. It was encountered in 79 (51.3%) observations out of 154 cases. In women, the most common shape was the intermediate. It was encountered in 51 (42.9%) of the 119 cases. The elongated shape was more common in males than in females (Table 1, p<0.05). There was no difference for intermediate and round shape between groups (table 1, p>0.05).

Table 1. Three main splenic shapes based on the splenic index				
Splenic shape	Males n (%)	Females n (%)	t	p value
Elongated (<63%)	79 (51.3)	45 (37.8)	2.2506	< 0.05
Intermediate (63-75%)	57 (37)	51 (42.9)	0.9872	> 0.05
Round (>76%)	18 (11.7)	23 (19.3)	1.7081	> 0.05
Total	154 (56.4)	119 (43.6)	2.1149	< 0.05

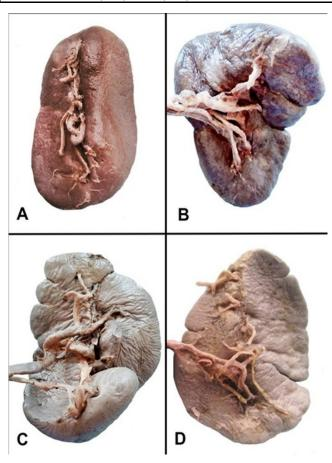

Figure 3: Splenic fissure. A: spleen without fissures; B: superior margin fissures; C: inferior margin fissures; D: fissures on both margins.

Based on Michels classification the clinoid (wedge) shape was encountered in 102 (37.74%) cases, triangular in 59 (21.83%) and tetrahedral in 30 (11.1%). There was no difference between sex (p>0.05). In 30.26% the shape of the spleen couldn't be classified according to Michels classification. These shapes encountered in our study are demonstrated in figure 2. In 21 cases (7.77%) the spleen had a flat shape; in 27 (9.99%) – dome-shaped; in 1 case (0.37%) – Z-shape; in 18 (6.66%) – round shape; in 6 (2.22%) – irregular shape; in 2 (0.66%) - shape with a node

in the hilum; in 1 (0.37%) – rhomboid shape, in 2 (0.74%) – bilobed shape and in 4 cases (1.48%) – lobular shape.

In our study, undertaken on 273 specimens, the splenic fissures located on the upper edge of the organ were found in 81 (29.91%) cases, and also on the lower edge - in 41 (14.02%) cases. In 13 (4.67%) cases fissures were encountered on both sides. In 148 (51.4%) cases the spleen had no fissures on its surface. The variability of splenic fissures is demonstrated in Figure 3.

4. DISCUSSION

Splenic variations and anomalies are important to consider for avoiding diagnostic pitfalls [7]. The vast introduction of imaging techniques leads to increased discovery of various anomalies and variations the often require further evaluation [8].

Different shapes of the spleen have been described in the literature. Inakov A.K. in 1985 proposed a formula and classification of the splenic shapes. He identified three main shapes based on the dimensions of the spleen. While studying the shape of the spleen in newborns, infants and children, he considered the shape of the spleen changes during lifetime. In the neonatal period, the intermediate shape of the spleen is the most common (76%), and the less common are the elongated shape (18%) and round shape (6%). During infancy, the prevalence of the intermediate shape decreases to 46%. At the same time, the elongated and round shapes are more common (36% and 18% of cases, respectively). During early childhood, the elongated shape of the spleen is more common (53%) and less common is the round shape (8%). At this age, the intermediate shape of the spleen was detected in 39% of cases [9, 10]. We also found that the round shape of the spleen is less common compared to elongated and intermediary.

Michels describes three shapes of the spleen: wedge, tetrahedral, and triangular and other authors support his findings. It seems that three splenic shapes are described in several studies: clinoid (44%), tetrahedral (42%) and triangular (14%) (Figure 1) [5, 11]. Similarly, we found the three most common shapes described by Michels. However, we also encountered several rare shapes. Authors report other splenic shapes which are encountered less frequently such as irregular shape (12.5%), dome-shaped (10%), oblong shape (7.5%) and a completely round shape (5%) [12]. Besides, the classical wedge, triangular and tetrahedral shapes of the spleen; we also encountered a flat shape, dome-shaped, Z-shaped, round shape, irregular shape, rhomboid shape, shape with a node, bilobed shape

and lobular shape (Figure 2). Some of these shapes may be mistaken as tumors, lacerations and other pathological conditions, therefore requiring additional investigations.

The spleen with multiple lobes is a normal shape of the spleen and is not associated with any pathological condition. Deep fissures, sometimes called crenae splenis, can reach 2-3 cm in depth and are located mainly on the diaphragmatic surface and especially on the upper pole [7]. Splenic fissures located on the upper pole of the organ are found in 70-98% of cases. However, it is important to note that, although they are common, they have a different depth and morphology [13]. Splenic fissures located on the lower pole are less common and are seen in 2-32% of cases [7, 13]. We found similar results that fissures on the upper pole are almost two times more common than on the inferior surface. Sometimes, in patients with abdominal trauma, these lobulations can be misinterpreted as splenic lacerations. For this reason, it should be in mind that the anatomical shape of the splenic lobulation may be confused with a rupture of the spleen [14]. We do not consider accessory spleens as a distinct splenic shape as this is a separate morphological variation. However, accessory spleens seem to arise due to prominent lobulations and in the areas with deep fissures.

Such variations in the morphology of the spleen are remnants of the channels that initially separated the splenic lobes during fetal development. Rarely, splenic lobules may be associated with other congenital forms, such as the short pancreas, or may be misdiagnosed as renal or gastric tumors [9, 10, 15].

In healthy subjects the spleen is rarely palpable. However, it can enlarge in different conditions such as infectious (malaria), autoimmune (sarcoidosis), hematological (leukemia) and other. In this state it becomes palpable and in case of prominent lobulations seems as a multilobular thick mass [12]. Moreover, prominent splenic fissures can be misdiagnosed as lacerations in patients with abdominal trauma [16].

The lobulations and irregularity encountered in shape of some spleens might be attributed to the development of the spleen that arises from proliferation of the mesenchymal cells in-between the two layers of middle portion of dorsal mesogastrium. This divides the mesogastrium into two portions. Ventral part connecting the spleen with the stomach is called gastrosplenic ligament while the dorsal part called lienorenal ligament is shifted from the midline to the left side and connects it with the left kidney [17].

Most often, splenic abnormalities are noted incidentally during imaging studies performed for another indication. Therefore, clinician's knowledge of normal and abnormal findings helps to prevent unnecessary intervention or workup for incidental or benign lesions [18].

5. CONCLUSIONS

The spleen has various shapes beyond the classical wedge, triangular and tetrahedral. There are various classifications based on dimensions and visual interpretation of the organ. All of these shapes do not represent a pathological finding but in certain situation may require further analysis and interpretation depending on the imaging technique and experience of the physician. Some of the variations of developmental can be mistaken as lacerations in trauma patients therefore require careful evaluation during diagnostic procedures.

6. REFERENCES

- 1. Micheli F. Unmittelbare Effekte der Splenektomie bei einem Fall von erworbenem hämolytischen splenomegalischen Ikterus Typus Hayem-Widal (spleno-hämolytischer Ikterus). Wien Klin Wochenschr. 1911;1(24):1269-74.
- 2. Kaznelson P. Zur Entstehnung der Blutplättchen. Verhandlungen der Deutsche(n). Ges Innere Med. 1922;34:557-8.
- 3. Morgenstem L. A History of Splenectomy. In: Hiatt JR, Phillips EH, Morgenstern L, editors. Surgical Diseases of the Spleen. Berlin, Heidelberg: Springer Berlin Heidelberg; 1997:3-14.
- Covanțev S, Mazuruc N, Belic O. An unusual case of colon vascularization by the inferior mesenteric artery. J Vasc Bras. 2017;16(1):52-55. doi: 10.1590/1677-5449.009315.
- 5. Skandalakis PN, Colborn GL, Skandalakis LJ, Richardson DD, Mitchell WE Jr, Skandalakis JE. The surgical anatomy of the spleen. Surg Clin North Am. 1993;73(4):747-68. doi: 10.1016/s0039-6109(16)46083-4.
- 6. Mazuruc N, Covantev S, Belic O. A Case of Unusual Vascularization of Upper Abdominal Cavity' Organs. Case Rep Vasc Med. 2018;2018:5738037. doi: 10.1155/2018/5738037.
- 7. Yildiz AE, Ariyurek MO, Karcaaltincaba M. Splenic anomalies of shape, size, and location: pictorial essay. ScientificWorldJournal. 2013;2013:321810. doi: 10.1155/2013/321810.
- 8. Chen MJ, Huang MJ, Chang WH, Wang TE, Wang HY, Chu CH, et al. Ultrasonography of splenic abnormalities. World J Gastroenterol. 2005;11(26):4061-6. doi: 10.3748/wjg.v11.i26.4061.
- 9. De Rosa F, Lapiccirella G. [Splenic lobulation simulating a gastric neoformation. The diagnostic value of echography]. Radiol Med. 1994;87(4):521-2.

- 10. Varga I, Babala J, Kachlik D. Anatomic variations of the spleen: current state of terminology, classification, and embryological background. Surg Radiol Anat. 2018;40(1):21-9. doi: 10.1007/s00276-017-1893-0.
- 11. Inakov AK. [Anatomy and topography of the human spleen in postnatal ontogenesis. Ontogenesis and age-related anatomy of the human circulatory and lymphatic systems]. M. 1983: 32-6.
- 12. Umarani S, Sivaraj R, Ananthi V, Muniappan V. Morphological variations of spleen: a cadaveric study in south indian population. Int J Anat Res. 2018;6 (1.2):4914-19. doi: 10.16965/ijar.2017.506.
- 13. Das S, Abd Latiff A, Suhaimi FH, Ghazalli H, Othman F. Anomalous splenic notches: a cadaveric study with clinical importance. Bratisl Lek Listy. 2008;109(11):513-6.
- 14. Benelli G, Bonardi R, Parziale M, Campari PF. [Role of echography in the differential diagnosis of accessory lobulations and small capsular traumatic fissures of the spleen]. Radiol Med. 1992;84(6):770-3.
- 15. Drut RM, Drut R, Gilbert-Barness E, Reynolds JF Jr. Abnormal spleen lobulation and short pancreas. Birth Defects Orig Artic Ser. 1993;29(1):345-52
- 16. Covantev S, Uzdenov R, Zabudskaya K, Belic O. Splenic abscess and accessory liver fissure: When anatomy meets surgery. Int Med. 2021;3(2):69-70. doi: 10.5455/im.38116.
- 17. Hegazy A. Clinical embryology for medical students and postgraduate doctors. Lap Lambert Academic Publishing; 2014.
- 18. Coffey W, Balasubramanya R. Spleen Imaging. Treasure Island (FL): StatPearls Publishing; 2021.